Urticaria

Pearls



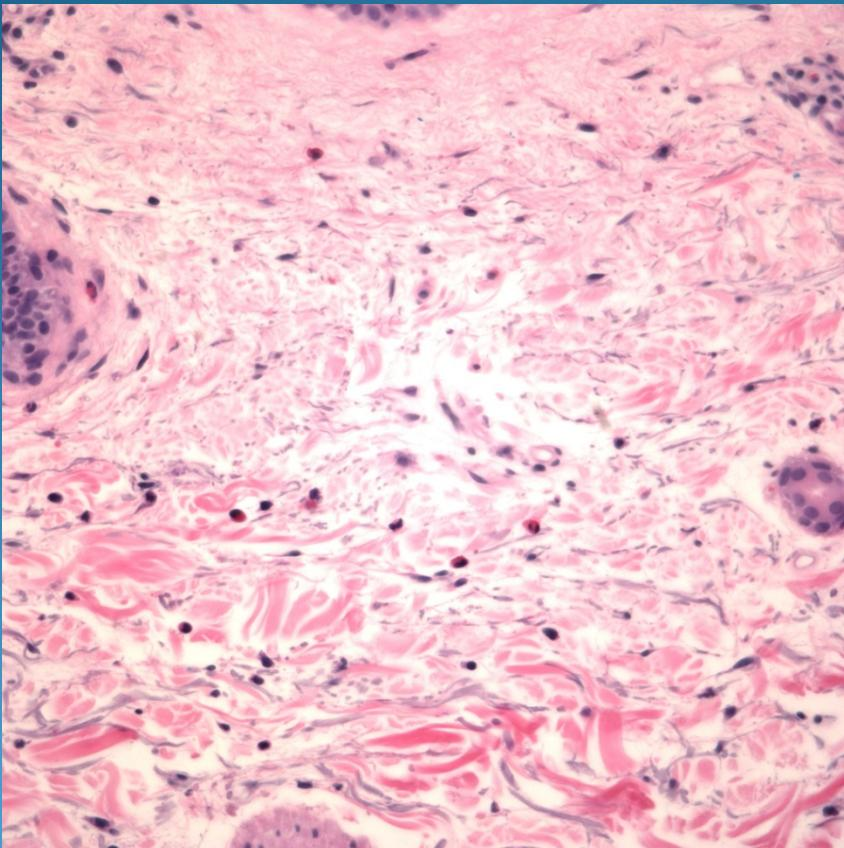

- Cell poor perivascular and interstitial mixed cell infiltrate of eosinophils and neutrophils
- Papillary dermal edema
- Rule out vasculitis/interface dermatitis